



PATIENT

Fred Fabiano

PRESENTING CLINICAL SIGNS

History: HW positive. Collapse episode.
Current medications:

SPECIES

Canine

BREED

Golden Mix

SEX

Male Neutered

AGE

1 year

WEIGHT

22 lbs

INTERPRETED BY

Maggie Machen Lamy,
DVM, DACVIM
(Cardiology)

HOLTER MONITOR FINDINGS AND RHYTHM ASSESSMENT

Time analyzed	22:56h
Mean heart rate	82bpm
Maximum heart rate	200bpm
Minimum heart rate	36bpm
VPCs	0
APCs	0

Interpretation: Underlying normal sinus rhythm with presumably appropriate rate variation. Occasional pauses while sleeping. Max HR appears sinus in origin. No ectopy, extended pauses, AV block or other dysrhythmias appreciated.

RECOMMENDATIONS

Apparently normal recording. No significant pauses are noted, and no malignant arrhythmias identified. The max HR appears sinus in origin, without obvious SVT or VT.

No cause for collapse is seen here. Highly recommended an echocardiogram given HW positive status, as this may be a related issue (ie PAH). If the patient continues to experience collapse episodes without a clear cause, consider use of a mobile device such as an AliveCor (kardia) or implantation of an event monitor. That being said, suspicion is low in this case and other possibilities should be considered such as a musculoskeletal abnormality, BP swings, etc.

No medications are indicated at this time.

IMAGING PERFORMED BY

IMAGES

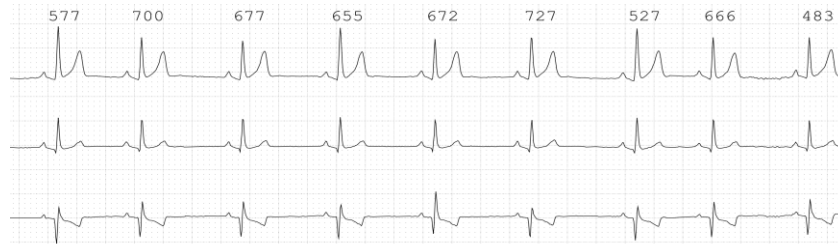

NSR

The information and recommendations provided are based on the images presented by the referring veterinarian. No evaluation can be communicated regarding pathology that was not visible in the image/video clips provided.

HOSPITAL NAME

Rockaway AH

REFERRING VET

Dr. Maniar

Thank you for this referral. If the clinical or image interpretation does not parallel your findings or if I can be of any further assistance please contact me.

INVOICE

28619

Maggie Machen Lamy, DVM
Diplomate of the American College of Veterinary Internal Medicine (Cardiology)
info@sonopath.com

DATE

1/29/23